

World Journal of *Dermatology*

World J Dermatol 2020 August 25; 8(1): 1-9



CASE REPORT

- 1 Rhinocerebral mucormycosis caused by *Rhizopus oryzae* in a patient with acute myeloid leukemia: A case report

Feng YH, Guo WW, Wang YR, Shi WX, Liu C, Li DM, Qiu Y, Shi DM

ABOUT COVER

Editors-in-Chief of *World Journal of Dermatology*, Dr. Zekayi Kutlubay has been an Associate Professor of Dermatology at the Istanbul University-Cerrahpaşa, Cerrahpaşa Medical Faculty in Istanbul, Turkey since 2014. He also currently serves as the Physician-in-Chief at Cerrahpaşa School of Medicine, as a member of the Ministry of Justice, Forensic Medicine Institution İstanbul Office, and as an executive board member of the Cerrahpaşa Behçet's Disease Research Center. Dr. Kutlubay completed his medical degree and dermatology specialization at the Cerrahpaşa School of Medicine. Subsequently, he trained in mesotherapy and cosmetic dermatology in Paris, France. Dr. Kutlubay's ongoing clinical and research interests include psoriasis, pediatric dermatology, autoimmune bullous diseases, sexually transmitted diseases, urticaria and allergic diseases, Behçet's disease, vasculitis, lasers, cosmetic dermatology, hair diseases, mesotherapy, botulinum toxin, and fillers. (L-Editor: Filipodia)

AIMS AND SCOPE

The primary aim of *World Journal of Dermatology* (WJD, *World J Dermatol*) is to provide scholars and readers from various fields of dermatology with a platform to publish high-quality basic and clinical research articles and communicate their research findings online.

WJD mainly publishes articles reporting research results and findings obtained in the field of dermatology and covering a wide range of topics including acneiform eruptions, acute generalized exanthematous pustulosis, angiolymphoid hyperplasia with eosinophilia, breast diseases, cutaneous fistula, dermatitis, dermatomyositis, erythema, exanthema, facial dermatoses, foot diseases, hair diseases, hand dermatoses, keratoacanthoma, keratosis, leg dermatoses, lipomatosis, lupus erythematosus, mastocytosis, morrellons disease, nail diseases etc.

INDEXING/ABSTRACTING

World Journal of Dermatology is now indexed in China National Knowledge Infrastructure (CNKI), China Science and Technology Journal Database (CSTJ), and Superstar Journals Database.

RESPONSIBLE EDITORS FOR THIS ISSUE

Production Editor: Yan-Xia Xing; Production Department Director: Xiang Li; Editorial Office Director: Ya-Juan Ma.

NAME OF JOURNAL

World Journal of Dermatology

ISSN

ISSN 2218-6190 (online)

LAUNCH DATE

June 2, 2012

FREQUENCY

Irregular

EDITORS-IN-CHIEF

Zekayi Kutlubay

EDITORIAL BOARD MEMBERS

<https://www.wjnet.com/2218-6190/editorialboard.htm>

PUBLICATION DATE

August 25, 2020

COPYRIGHT

© 2019 Baishideng Publishing Group Inc

INSTRUCTIONS TO AUTHORS

<https://www.wjnet.com/bpg/gerinfo/204>

GUIDELINES FOR ETHICS DOCUMENTS

<https://www.wjnet.com/bpg/GerInfo/287>

GUIDELINES FOR NON-NATIVE SPEAKERS OF ENGLISH

<https://www.wjnet.com/bpg/gerinfo/240>

PUBLICATION ETHICS

<https://www.wjnet.com/bpg/GerInfo/288>

PUBLICATION MISCONDUCT

<https://www.wjnet.com/bpg/gerinfo/208>

ARTICLE PROCESSING CHARGE

<https://www.wjnet.com/bpg/gerinfo/242>

STEPS FOR SUBMITTING MANUSCRIPTS

<https://www.wjnet.com/bpg/GerInfo/239>

ONLINE SUBMISSION

<https://www.f6publishing.com>



Rhinocerebral mucormycosis caused by *Rhizopus oryzae* in a patient with acute myeloid leukemia: A case report

Ya-Hui Feng, Wen-Wen Guo, Ya-Ru Wang, Wen-Xia Shi, Chen Liu, Dong-Mei Li, Ying Qiu, Dong-Mei Shi

ORCID number: Ya-Hui Feng 0000-0003-4512-830X; Wen-Wen Guo 0000-0001-6082-9070; Ya-Ru Wang 0000-0002-6107-421X; Wen-Xia Shi 0000-0002-9787-7399; Chen Liu 0000-0001-9289-2875; Dong-Mei Li 0000-0002-1550-9526; Ying Qiu 0000-0001-9748-8214; Dong-Mei Shi 0000-0002-0886-4191.

Author contributions: Shi DM and Qiu Y designed the case report; Feng YH, Shi DM, and Li DM analyzed all the data and wrote the manuscript; Guo WW, Wang YR, Shi WX, and Liu C collected the information; all authors read and approved the final manuscript.

Supported by National Natural Science Foundation of China, No. 81773337; Medical and Health Science Technology Project of Shandong Province, No. 2017WS345; and Traditional Chinese Medicine Science and Technology Development Plans of Shandong Province, No. 2017-415.

Informed consent statement:

Informed written consent was obtained from the patient for publication of this report and any accompanying images.

Conflict-of-interest statement: The authors declare no conflicts of interest related to this manuscript.

CARE Checklist (2016) statement:

Ya-Hui Feng, Wen-Xia Shi, Department of Clinical Medicine, Jining Medical University, Jining 272067, Shandong Province, China

Wen-Wen Guo, Department of Hematology, Jining No. 1 People's Hospital, Jining 272067, Shandong Province, China

Ya-Ru Wang, Ying Qiu, Department of Dermatology, Jining No. 1 People's Hospital, Jining 272067, Shandong Province, China

Chen Liu, Laboratory of Clinical Mycology, Jining No. 1 People's Hospital, Jining 272067, Shandong Province, China

Dong-Mei Li, Medical Center, Georgetown University, Washington, DC 20057, United States

Dong-Mei Shi, Laboratory of Medical Mycology, Department of Dermatology, Jining No. 1 People's Hospital, Jining 272067, Shandong Province, China

Corresponding author: Dong-Mei Shi, MD, PhD, Chief Doctor, Laboratory of Medical Mycology, Department of Dermatology, Jining No. 1 People's Hospital, No. 6 Jiankang Road, Jining 272067, Shandong Province, China. shidongmei28@163.com

Abstract

BACKGROUND

Rhinocerebral mucormycosis (RCM) is a rare fatal fungal infection which is on the increase among immunocompromised hosts such as patients who have had hematological cancers, or have received immunosuppressive drugs, corticosteroids, or other T cell suppressing agents.

CASE SUMMARY

We report a case of RCM caused by *Rhizopus oryzae*, one of the most common opportunistic pathogens, in a patient suffering from a fourth relapse of acute myeloid leukemia. The patient developed RCM after he had received long-term antibiotic agents and corticosteroids. The pathogen was isolated three times from nasal secretions collected from the deep parts of the nasal cavity and was identified by morphology and internal transcribed spacer sequencing. Blood infection was excluded by droplet digital polymerase chain reaction and blood culture. The patient was empirically treated with caspofungin and voriconazole for several days while the lesions continued to progress. The patient was given amphotericin B in combination with caspofungin after RCM was suspected, and

The authors have read the CARE Checklist (2016), and the manuscript was prepared and revised according to the CARE Checklist (2016).

Open-Access: This article is an open-access article that was selected by an in-house editor and fully peer-reviewed by external reviewers. It is distributed in accordance with the Creative Commons Attribution NonCommercial (CC BY-NC 4.0) license, which permits others to distribute, remix, adapt, build upon this work non-commercially, and license their derivative works on different terms, provided the original work is properly cited and the use is non-commercial. See: <http://creativecommons.org/licenses/by-nc/4.0/>

Manuscript source: Unsolicited manuscript

Received: January 29, 2020

Peer-review started: January 29, 2020

First decision: May 5, 2020

Revised: May 29, 2020

Accepted: June 20, 2020

Article in press: June 20, 2020

Published online: August 25, 2020

P-Reviewer: Moschovi MA

S-Editor: Yan JP

L-Editor: Wang TQ

P-Editor: Xing YX



the lesions improved over the course of treatment, which lasted several days. However, the patient eventually died of the primary disease.

CONCLUSION

This case indicates that immunosuppressive drugs, including corticosteroids and antimetabolites in hematological tumor, do increase the risk of infections of this type. Early diagnosis, prompt and frequent surgical debridement, and treatment with amphotericin B without delay are all essential in combatting RCM.

Key words: Mucormycosis; Rhinocerebral mucormycosis; *Rhizopus oryzae*; Acute myeloid leukemia; Amphotericin B; Droplet digital polymerase chain reaction; Case report

©The Author(s) 2020. Published by Baishideng Publishing Group Inc. All rights reserved.

Core tip: *Rhizopus oryzae*, a common but also useful environmental fungus, is usually employed in the brewing industry. Cases of rhinocerebral mucormycosis in humans are relatively rare. The case we report confirmed the pathogenic fungi through repeated molecular identification and advanced droplet digital polymerase chain reaction technology. We also discuss the patient's laboratory test results and the early inefficacy of azole antifungal drugs. The high-risk factors and effective treatment for *Rhizopus oryzae* in such patients are also discussed.

Citation: Feng YH, Guo WW, Wang YR, Shi WX, Liu C, Li DM, Qiu Y, Shi DM. Rhinocerebral mucormycosis caused by *Rhizopus oryzae* in a patient with acute myeloid leukemia: A case report. *World J Dermatol* 2020; 8(1): 1-9

URL: <https://www.wjgnet.com/2218-6190/full/v8/i1/1.htm>

DOI: <https://dx.doi.org/10.5314/wjd.v8.i1.1>

INTRODUCTION

The fungal infection rhinocerebral mucormycosis (RCM) – the most common manifestation of mucormycosis – is usually fatal. The principal pathogenic genera in this family are *Rhizopus*, *Mucor*, and *Basidia*. *Rhizopus oryzae* (*R. oryzae*), one member of *Rhizopus*, is routinely found in soil, decaying vegetable matter, and other organic matter.

R. oryzae is an opportunistic pathogen in patients suffering from various immunocompromised conditions, including poorly controlled diabetes, kidney failure, organ transplantation, as well as the common outcomes of chemotherapy and immunosuppressive drug treatment^[1]. According to the Centers for Disease Control and Prevention, five Americans died of RCM in 2001. The incidence of mucormycosis in general is difficult to estimate because early case reports lack etiological evidence at the molecular level. However, a search of domestic and foreign literature using "*Rhizopus oryzae*" and "mucormycosis" as keywords indicates that the incidence of mucormycosis caused by *R. oryzae* has increased markedly.

Here, we present a case of RCM in a 16-year-old patient with acute myeloid leukemia (AML) in China. The diagnosis was confirmed by typical clinical manifestations and repeated mycological identification of *R. oryzae* from nasal secretions. The patient was empirically treated with a combination of voriconazole and caspofungin during etiological examination and was switched to amphotericin B after mycological confirmation. Although the lesions improved after the treatment with amphotericin B, the patient unfortunately died of the primary disease 3 wk later.

CASE PRESENTATION

Clinical summary

At day -45, a 16-year-old male patient was treated with fludarabine, and a high dose of cytarabine and granulocyte colony stimulating factor after a fourth relapse of AML. However, severe myelosuppression developed during this treatment, which led to a

high fever and positive detection of a multiple-drug resistant *Escherichia coli* (*E. coli*) in his blood culture. The bacterial infection was alleviated through a 9-d treatment with meropenem and vancomycin. Shortly after controlling the bacterial infection (at day -15), the patient developed redness and swelling of the left side of the nose without obvious cause. At day -14, the anterior endoscopic examination revealed that the left nasal cavity was full of gray and white, jelly-like secretions. No immediate special treatment was given, and the lesion became further aggravated over 3 d. A black crust overlaid on the left turbinate was also seen under rhinoscopy. At day -10, a topical voriconazole rinse at a concentration of (5 mg/mL) was used for external drainage in the nasal cavity along with a ketoconazole ointment (1%). However, the lesion continued to enlarge, and symptoms did not subside.

Pathological findings

At day 0, the Medical Fungus Laboratory of the First People's Hospital of Jining was called in for a first consultation. The examination found that the lesion area was about half the size of the patient's palm at that time. The black scab surface was dry with active bleeding and swelling on the central area of the face (Figure 1). The left nasal cavity of the patient was filled with brown-red viscous liquid, and the left naris was almost occluded.

At day 0, after cleaning a few times with aseptic disposable swabs, smear samples were collected from the secretions outside and inside the nasal cavity. Under a microscope, thick and undivided hyphae, spherical sporangia-like structures, and spores were seen that were similar to the morphological characteristics of Mucorales (Figure 2B).

At day 0, the secretion samples from deep tissues were cultured at 33 °C on SDA and PDA media with chloramphenicol and actinomycin, respectively. The fungal isolate grew fast in both media and grayish-white filaments completely filled the 10 cm petri dish in 3 d (Figure 2A), forming typical non-septate or sparsely septate hyphae, spore-filled sporangia, sporangiophores, and rhizoids (Figure 2C-E). The unambiguous rhizoids (Figure 2C) are root-like structures arising from stolon hyphae opposite to sporangia.

At day +3, the identity of the isolated agent was further confirmed by sequencing of the ITS1/ITS4 region of rRNA. When compared with reference sequences in GenBank, our target sequence obtained a 100% coverage and 98.9% homology with *R. oryzae* No. F-22, and a 99% coverage and 99.05% homology with *R. oryzae* No. su-b3. Our sequencing data can be accessed in GenBank with registration number MN8419196.

At day +2, to determine the possibility of fungemia, a venous blood sample was also collected, and fungal genomic DNA was detected following the whole blood DNA extraction and the droplet quantitative polymerase chain reaction (PCR) technology. The primers and corresponding fluorescent probes for fungal identification based on the 18S sequence are: Forward primer: 5'-TTGGTGGAGTGATTTGTCTGCT-3'; reverse primer: 5'-TCTAAGGGCATCACAGACCTG-3'; probe: FAM-TTAACCTACTAAATAGTGCTGCTAGC-BHQ1. However, the PCR result was negative (Figure 3).

At day +6, *R. oryzae* was detected a second time in culture in a second nasal sample set.

Laboratory examinations

At day -10, after the first suspicion of fungal infection, a culture of extranasal secretion identified *Aspergillus fumigatus*, a serological test for *Aspergillus* was positive, and fungal D-glucan was 72.17 pg/mL. Intravenous injection of 50 mg caspofungin once a day was added to the regimen for a presumed *Aspergillus* infection, and platelet count was extremely low (1×10^9 platelet per liter).

Imaging examinations

Cranio-cerebral computed tomography (CT) examination was performed when the patient first developed symptoms, but no obvious abnormality on brain CT was found in the early stages of infection. Since platelet count was extremely low (1×10^9 platelet per liter), the collapsed soft tissue on the nose began to exhibit profuse bleeding when touched. Due to this infection and the primary disease, the patient was extremely weak. Since the hospital facilities were limited, a bedside CT examination was not possible. In addition, for purely economic reasons, patients with long-term illnesses and a poor prognosis for the primary disease are often exempted from more invasive tests (and expense) if the patient and the family agree. So further biopsy and/or histopathological examination and brain magnetic resonance imaging were not



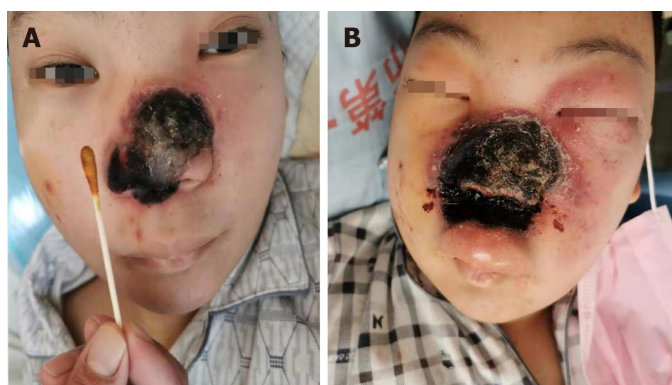

Figure 1 Before treatment with amphotericin B and one week after treatment with amphotericin B. A: Before treatment with Amphotericin B; B: One week after treatment with amphotericin B.

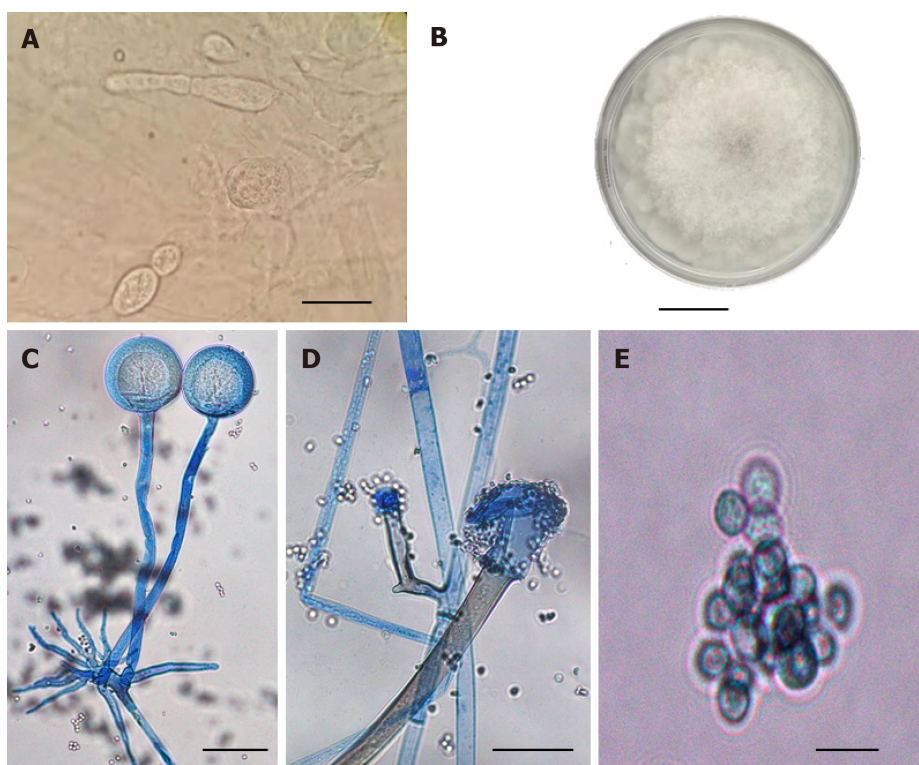

Figure 2 Pathological findings. A: The patient's secretion was cultured at 33 °C for 3 d, and the morphology of fungal colony was observed; B: Typical sporangium and junction structure can be seen by direct microscopic examination of the patient's secretion; C: Typical spherical sporangium and developed rhizoid and sporophyte can be found by slide culture and lactophenol cotton blue staining; D: The shape of the sporangium after spores are released; E: Spore morphology of pathogenic fungi (regular round spore, with the range of diameter from 4.7 μm to 5.0 μm). All the scale bars represent 10 μm.

performed.

FINAL DIAGNOSIS

Based on the clinical findings above, along with pathological findings, the patient was diagnosed with RCM.

TREATMENT

At day 0, amphotericin B at a dosage of 25 mg/d was initiated under the suspicion of RCM and increased to 30 mg/d 3 d later, which did not prevent the necrotic

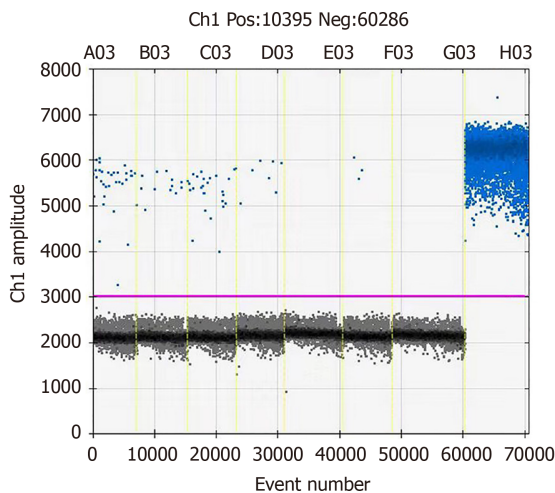

Figure 3 The patient's blood sample was collected and detected for fungal DNA by droplet digital polymerase chain reaction. E03, G03, and H03 represent the patient's blood sample, negative control, and positive control, respectively. The results show that there are a large number of negative events in the patient's sample. No blood infection was detected in the patients with positive events.

progression as the lesion became enlarged by another 33% and sharp pain began which required sedatives to relieve. The central area of the patient's face became swollen, spreading to the orbit and upper lip (Figure 1A). At day +6, however, the consistency of the results from the two separate samplings and clinical manifestation all supported RCM in this patient. Systemic amphotericin B was then increased to 35 mg per day and cold wet compress with amphotericin B was topically applied twice a day. After this high dosage of amphotericin B for 5 d, the affected area ceased to expand and the swelling on the periorbital and upper lip of the patient was also reduced.

OUTCOME AND FOLLOW-UP

Unfortunately, the patient died of circulatory failure due to the primary disease at day +21.

DISCUSSION

Mucormycosis is an opportunistic and highly invasive fungal infection. The mortality rate is as high as 50%-85% and rises to 100% in the disseminated type when untreated^[2-4]. It tends to occur in patients with hematological malignancies and in patients undergoing both hematopoietic cell transplantation and solid organ transplantation^[5,6]. Cutaneous, pulmonary, rhinofacial, and disseminated mucormycosis are common clinical types. In a study of patients with hematological malignancies, mucormycosis in the lung and orbital sinuses appeared in 64% and 24% of the cases, respectively, while brain involvement and disseminated infection appeared in only 19% and 8% of cases, respectively^[7,8]. There are few reports of human infections due to *R. oryzae*. The regional distribution of cases reported in the last 5 years (Figure 4) shows that the Middle East and South Asia are two areas with a high incidence of *R. oryzae*-related infections. By searching the relevant case reports at home and abroad with the keywords "Rhinocerebral mucormycosis" and "*Rhizopus oryzae*", we found 14 cases of *R. oryzae* infection confirmed by molecular identification and effective treatment^[9-17] (Table 1).

Among these 14 cases, 5 had nasal and peripheral soft tissue necrosis, 6 had soft tissue swelling, 2 had sinusitis, and 1 had headache and nosebleed as initial manifestations. The underlying and possibly aggravating conditions of the patients were also reviewed, and we found 4 cases involving diabetes alone and 5 cases with malignant tumors such as leukemia or lymphoma, of which 3 were receiving chemotherapy at the time of infection. There were also 3 cases of diabetes mellitus complicated with leukemia or other malignant tumors, 1 case of hyperlipidemia and renal insufficiency, and 1 case of immunosuppressive therapy for ulcerative colitis.

Table 1 Rhinocerebral mucormycosis caused by *Rhizopus oryzae*

Case	Clinical presentation	Clinical symptoms	Underlying disease	Treatment
1	Rhinocerebral mucormycosis	Headache, nosebleed	Hypertension and renal insufficiency	Posaconazole ^[9]
2	Rhinocerebral mucormycosis	Nasal soft tissue necrosis	Ulcerative colitis and immunosuppressive therapy	Liposomal amphotericin B ^[10]
3	Rhinocerebral mucormycosis	Sinusitis	Leukemia and iatrogenic diabetes	Amphotericin B ^[11]
4	Rhinocerebral mucormycosis	Sinusitis	Leukemia and iatrogenic diabetes	Surgical operation and amphotericin B ^[11]
5	Rhinocerebral mucormycosis	Nasal soft tissue necrosis	Chemotherapy of lymphoma	Posaconazole ^[11]
6	Rhinocerebral mucormycosis	Orbital swelling	Chemotherapy of lymphoma	Posaconazole ^[11]
7	Rhinocerebral mucormycosis	Nasal soft tissue necrosis	Leukemia	Liposomal amphotericin B ^[12]
8	Rhinocerebral mucormycosis	Headache and nosebleed	Diabetes	Amphotericin B ^[13]
9	Rhinocerebral mucormycosis	Nasal soft tissue necrosis	Diabetes	Posaconazole ^[14]
10	Rhinocerebral mucormycosis	Turbinate and orbital swelling	Leukemia	Liposomal amphotericin B ^[14]
11	Rhinocerebral mucormycosis	Turbinate and orbital swelling	Diabetes	Liposomal amphotericin B and posaconazole ^[15]
12	Rhinocerebral mucormycosis	Sinusitis and turbinate swelling	Chemotherapy of malignant tumor and diabetes	Liposomal amphotericin B and posaconazole ^[15]
13	Rhinocerebral mucormycosis	Nasal swelling and turbinate necrosis	Diabetes	Liposomal amphotericin B ^[16]
14	Rhinocerebral mucormycosis	Nosebleed, facial swelling	Lymphoma	Amphotericin B ^[17]

The above data show that diabetes, leukemia, and malignant tumors are the most common risk factors for RCM induced by *R. oryzae*. At the same time, swelling and necrosis of the nose and surrounding soft tissue was the most common initial manifestation. Therefore, patients with the above risk factors should be screened immediately once the corresponding clinical symptoms appear, and it is necessary to rule out Mucor fungal infections such as *R. oryzae*. The treatment regimens of the 14 cases were reviewed. Eight cases were treated with amphotericin B or liposome amphotericin B, 4 treated with posaconazole alone, and 2 with a combination therapy. This shows that amphotericin B and liposome amphotericin B are the most commonly used and effective drugs in the treatment of RCM caused by *R. oryzae*, but their nephrotoxicity cannot be ignored. Therefore, posaconazole and other drugs may have higher application value in infected patients with renal insufficiency. However, incomplete knowledge of this disease and a lack of diligence in tracing the root cause pathogen may mislead clinicians as to the low incidence of this pathogen in China. We hope that this case report will strengthen the awareness of such diseases.

Vascular invasion that causes necrosis of the infected tissue is one of the most frustrating features of this disease^[18]. Rhinocerebral infection is usually induced by fungal spores in the air that spread to the orbital or intracranial structures through direct invasion or through blood vessels. Clinically, this case caused by *R. oryzae* had all the typical clinical manifestations of RCM. At first, it exhibited an erythematous and painful nodule in the nose and the surrounding soft tissue, which often leads to a history of broad-spectrum antibiotic treatment and then rapidly deteriorates to the formation of a black scab on top of the lesion and abundant purulent dark-red secretions in the nasal cavity. The above clinical symptoms are consistent with the most common initial symptoms in the case review. Prominent symptoms of vascular invasion and extranasal expansion^[19] were also presented in our patient, including fever, facial edema, ophthalmoplegia, exophthalmos (proptosis of the eyes), nervous system defects, and complete blindness. Besides the leukopenia in this case, other risk factors may promote mucormycosis development. First, glucocorticoids had long been

■ China ■ Australia ■ North and South America ■ South Asia ■ Middle East

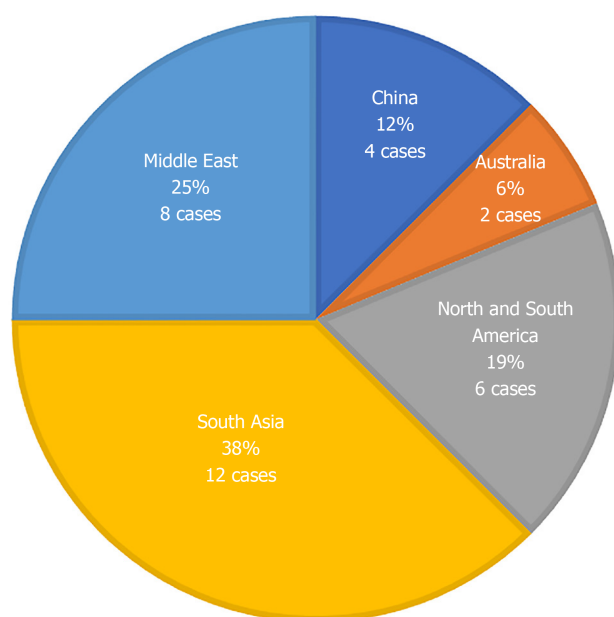

Figure 4 Distribution of rhinocerebral mucormycosis caused by *Rhizopus oryzae*.

used in this patient for leukemia treatment, which led to relatively high levels of blood sugar. Second, the failure of hematopoietic function due to bone marrow suppression caused an accumulation of free iron molecules in the body, which was demonstrated by blood tests. The promoted growth of *R. oryzae* by high iron and low pH in the blood of patients with hyperglycemia and acidosis has been reported elsewhere^[20,21]. High concentrations of glucose also increased the expression of GRP78 in endothelial cells, which assisted in pathogen attachment and invasion *via* the blood vessels^[21]. Third, the unconfirmed *Aspergillus* and confirmed *R. oryzae* were secondary to a broad-spectrum antibiotic treatment to counteract a multiple-drug resistant form of *E. coli*. Although the use of broad-spectrum antibiotics has not always been clearly recorded in the case review, based on the clinical characteristics of our patient, such risk factors should excite greater concern. At present, the generally accepted standard of diagnosis of RCM is etiology or histopathology^[22,23]. However, the ordinary histopathology could not be carried out in this patient due to the low coagulation function of the blood. The broad and non-septate hyphae, characteristic round or nearly round sporangia, and rhizoid structures shown in smear or/and culture samples collected at multiple times, all strongly suggested mucormycosis. The molecular identification confirmed the causative agent as *R. oryzae*.

The relevant imaging examination gave no specific clues at the onset of disease in our case. Even through imaging examination for diagnosis of RCM can be helpful, such an imaging examination often lacks typical features at the early stages of the disease. Typically, a large amount of low-density inflammatory exudates could be seen in the paranasal sinuses that can break through the periorbital bone wall, leading to corresponding bone destruction in the examination.

Test for fungal pathogens in venous blood samples of the patient was negative using droplet digital PCR technology in this study. The sensitivity of this PCR method has been noted in the early diagnosis of some systemic fungal infections^[24], and our result did exclude a disseminated mucormycosis, and it is possible that the formation of micro thrombus in the local nasal area may have hindered the entry of the fungal cells into the peripheral circulation. For RCM caused by *R. oryzae*, the presence of fungal infection may be confirmed earlier by droplet digital PCR of the secretion from the infection site; particularly in the case of culture of slow-growing fungi, this technique has irreplaceable advantages.

Comprehensive treatment can significantly reduce the mortality of this disease. According to the prospective analysis, the effective treatment would include early detection, timely treatment, active resection, intravenous injection of amphotericin B, and improvement of underlying conditions for mucormycosis rhinocephalus^[25]. Even through the primary ischemic necrosis may lead to fatal bacterial infection and early

surgical treatment is often very necessary, surgical treatment was obviously not an option in our patient due to his poor coagulation function. We chose intravenous injection and topical application of amphotericin B for treatment, which in fact slowed down the deterioration of the skin although the patient could not survive his primary condition. Polyene amphotericin B alone^[26], posaconazole and micafungin alone or in combination have all been recommended with good effects on mucormycosis caused by *Rhizopus* infection^[9,27]. However, one study on *R. oryzae* has identified mutations in the *CYP51A* gene and other related genes, which may increase the natural resistance of *R. oryzae* to azole drugs^[28] and may explain the transient *Aspergillus* isolation in our case. The *R. oryzae* in this patient was solely cultured positively one week post voriconazole and caspofungin treatment. There is a possibility that voriconazole combined with caspofungin was insufficient for this patient with mixed *Aspergillus* and *Rhizopus* infection. We infer that our patient may have mutations in *CYP51A*. The final mucormycosis in our patient was thus derived from an ineffective initial treatment after the *Aspergillus* was well controlled. Therefore, we should be more cautious in the treatment of *R. oryzae* with posaconazole and micafungin. In view of this, one should attach great importance to the etiological diagnosis of RCM in immunodeficient groups, because such patients may have multiple fungal infections, and a clear etiological diagnosis is essential for determining correct antifungal treatment.

CONCLUSION

RCM caused by *R. oryzae* is a relatively rare disease. Through more case reports, clinicians will better understand this intractable disease. The early detection and etiological diagnosis with early use of amphotericin B - supplemented with lesion removal and supportive treatment for any primary diseases - will significantly reduce the mortality of this fungal infection.

REFERENCES

- 1 **Kwon-Chung KJ.** Taxonomy of fungi causing mucormycosis and entomophthoromycosis (zygomycosis) and nomenclature of the disease: molecular mycologic perspectives. *Clin Infect Dis* 2012; **54** Suppl 1: S8-S15 [PMID: 22247451 DOI: 10.1093/cid/cir864]
- 2 **Hammond SP, Marty FM, Bryar JM, DeAngelo DJ, Baden LR.** Invasive fungal disease in patients treated for newly diagnosed acute leukemia. *Am J Hematol* 2010; **85**: 695-699 [PMID: 20652970 DOI: 10.1002/ajh.21776]
- 3 **Auberger J, Lass-Flörl C, Ulmer H, Nogler-Semenitz E, Clausen J, Gunsilius E, Einsele H, Gastl G, Nachbaur D.** Significant alterations in the epidemiology and treatment outcome of invasive fungal infections in patients with hematological malignancies. *Int J Hematol* 2008; **88**: 508-515 [PMID: 18982251 DOI: 10.1007/s12185-008-0184-2]
- 4 **Turner JH, Soudry E, Nayak JV, Hwang PH.** Survival outcomes in acute invasive fungal sinusitis: a systematic review and quantitative synthesis of published evidence. *Laryngoscope* 2013; **123**: 1112-1118 [PMID: 23300010 DOI: 10.1002/lary.23912]
- 5 **Roden MM, Zaoutis TE, Buchanan WL, Knudsen TA, Sarkisova TA, Schaufele RL, Sein M, Sein T, Chiou CC, Chu JH, Kontoyannis DP, Walsh TJ.** Epidemiology and outcome of zygomycosis: a review of 929 reported cases. *Clin Infect Dis* 2005; **41**: 634-653 [PMID: 16080086 DOI: 10.1086/432579]
- 6 **Marr KA, Carter RA, Crippa F, Wald A, Corey L.** Epidemiology and outcome of mould infections in hematopoietic stem cell transplant recipients. *Clin Infect Dis* 2002; **34**: 909-917 [PMID: 11880955 DOI: 10.1086/339202]
- 7 **Pagano L, Offidani M, Fianchi L, Nosari A, Candoni A, Picardi M, Corvatta L, D'Antonio D, Girmenia C, Martino P, Del Favero A; GIMEMA (Gruppo Italiano Malattie EMatologiche dell'Adulto) Infection Program.** Mucormycosis in hematologic patients. *Haematologica* 2004; **89**: 207-214 [PMID: 15003897 DOI: 10.1016/j.exphem.2003.11.001]
- 8 **Vidovic A, Arsic-Arsenijevic V, Tomin D, Djunic I, Jakovic R, Loncar Z, Barac A.** Proven invasive pulmonary mucormycosis successfully treated with amphotericin B and surgery in patient with acute myeloblastic leukemia: a case report. *J Med Case Rep* 2013; **7**: 263 [PMID: 24299522 DOI: 10.1186/1752-1947-7-263]
- 9 **Mohammadi R, Nazeri M, Sayedayn SM, Ehteram H.** A successful treatment of rhinocerebral mucormycosis due to *Rhizopus oryzae*. *J Res Med Sci* 2014; **19**: 72-74 [PMID: 24672569]
- 10 **Najafi N, Kermani F, Gholinejad Ghadi N, Aghili SR, Seifi Z, Roilides E, Shokohi T.** Fatal rhinocerebral mucormycosis in a patient with ulcerative colitis receiving azathioprine and corticosteroid. *Curr Med Mycol* 2019; **5**: 37-41 [PMID: 31049457 DOI: 10.18502/cmm.5.1.536]
- 11 **Muggeo P, Calore E, Decembrino N, Frenos S, De Leonardi F, Colombini A, Petruzzello F, Perruccio K, Berger M, Burnelli R, Zanazzo GA, Santoro N, Cesaro S.** Invasive mucormycosis in children with cancer: A retrospective study from the Infection Working Group of Italian Pediatric Hematology Oncology Association. *Mycoses* 2019; **62**: 165-170 [PMID: 30338581 DOI: 10.1111/myc.12862]

- 12 **El-Mahallawy HA**, Khedr R, Taha H, Shalaby L, Mostafa A. Investigation and Management of a Rhizomucor Outbreak in a Pediatric Cancer Hospital in Egypt. *Pediatr Blood Cancer* 2016; **63**: 171-173 [PMID: 26206711 DOI: 10.1002/pbc.25673]
- 13 **Mulki R**, Masab M, Eiger G, Perloff S. Lethargy and vision loss: successful management of rhinocerebral mucormycosis. *BMJ Case Rep* 2016; **2016**: bcr2016215855 [PMID: 27256997 DOI: 10.1136/bcr-2016-215855]
- 14 **Langford S**, Trubiano JA, Saxon S, Spelman D, Morrissey CO. Mucormycete infection or colonisation: experience of an Australian tertiary referral centre. *Mycoses* 2016; **59**: 291-295 [PMID: 26857435 DOI: 10.1111/myc.12467]
- 15 **El Zein S**, El-Cheikh J, El Zakhem A, Ibrahim D, Bazarbachi A, Kanj SS. Mucormycosis in hospitalized patients at a tertiary care center in Lebanon: a case series. *Infection* 2018; **46**: 811-821 [PMID: 30121719 DOI: 10.1007/s15010-018-1195-4]
- 16 **Erami M**, Shams-Ghahfarokhi M, Jahanshahi Z, Sharif A, Razzaghi-Abyaneh M. Rhinocerebral mucormycosis due to *Rhizopus oryzae* in a diabetic patient: a case report. *J Mycol Med* 2013; **23**: 123-129 [PMID: 23721995 DOI: 10.1016/j.mycmed.2013.04.002]
- 17 **Hilal AA**, Taj-Aldeen SJ, Mirghani AH. Rhinoorbital mucormycosis secondary to *Rhizopus oryzae*: a case report and literature review. *Ear Nose Throat J* 2004; **83**: 556, 558-560, 562 [PMID: 15487636]
- 18 **Artal R**, Agreda B, Serrano E, Alfonso JI, Vallés H. [Rhinocerebral mucormycosis: report on eight cases]. *Acta Otorrinolaringol Esp* 2010; **61**: 301-305 [PMID: 20207339 DOI: 10.1016/j.otorri.2010.01.003]
- 19 **Rajagopalan S**. Serious infections in elderly patients with diabetes mellitus. *Clin Infect Dis* 2005; **40**: 990-996 [PMID: 15824991 DOI: 10.1086/427690]
- 20 **Gebremariam T**, Lin L, Liu M, Kontoyiannis DP, French S, Edwards JE Jr, Filler SG, Ibrahim AS. Bicarbonate correction of ketoacidosis alters host-pathogen interactions and alleviates mucormycosis. *J Clin Invest* 2016; **126**: 2280-2294 [PMID: 27159390 DOI: 10.1172/JCI82744]
- 21 **Liu M**, Spellberg B, Phan QT, Fu Y, Fu Y, Lee AS, Edwards JE Jr, Filler SG, Ibrahim AS. The endothelial cell receptor GRP78 is required for mucormycosis pathogenesis in diabetic mice. *J Clin Invest* 2010; **120**: 1914-1924 [PMID: 20484814 DOI: 10.1172/JCI42164]
- 22 **Parikh SL**, Venkatraman G, DelGaudio JM. Invasive fungal sinusitis: a 15-year review from a single institution. *Am J Rhinol* 2004; **18**: 75-81 [PMID: 15152871 DOI: 10.1177/194589240401800202]
- 23 **Lerchenmüller C**, Göner M, Büchner T, Berdel WE. Rhinocerebral zygomycosis in a patient with acute lymphoblastic leukemia. *Ann Oncol* 2001; **12**: 415-419 [PMID: 11332157 DOI: 10.1023/a:1011119018112]
- 24 **Li HT**, Lin BC, Huang ZF, Yang CZ, Huang WM. [Clinical value of droplet digital PCR in rapid diagnosis of invasive fungal infection in neonates]. *Zhongguo Dang Dai Er Ke Za Zhi* 2019; **21**: 45-51 [PMID: 30675863]
- 25 **Ramadorai A**, Ravi P, Narayanan V. Rhinocerebral Mucormycosis: A Prospective Analysis of an Effective Treatment Protocol. *Ann Maxillofac Surg* 2019; **9**: 192-196 [PMID: 31293952 DOI: 10.4103/ams.ams_231_18]
- 26 **Chen CY**, Wen H. Antifungal mechanism of amphotericin B and its liposomes. *Zhongguo Zhenjunxue Zazhi* 2006; **5**: 312-314
- 27 **Chamdine O**, Gaur AH, Broniscer A. Effective treatment of cerebral mucormycosis associated with brain surgery. *Pediatr Infect Dis J* 2015; **34**: 542-543 [PMID: 25420158 DOI: 10.1097/INF.0000000000000626]
- 28 **Macedo D**, Leonardelli F, Dudiuk C, Theill L, Cabeza MS, Gamarra S, Garcia-Effron G. Molecular Confirmation of the Linkage between the *Rhizopus oryzae* CYP51A Gene Coding Region and Its Intrinsic Voriconazole and Fluconazole Resistance. *Antimicrob Agents Chemother* 2018; **62**: e00224-18 [PMID: 29891608 DOI: 10.1128/AAC.00224-18]



Published by **Baishideng Publishing Group Inc**
7041 Koll Center Parkway, Suite 160, Pleasanton, CA 94566, USA

Telephone: +1-925-3991568

E-mail: bpgoffice@wjgnet.com

Help Desk: <https://www.f6publishing.com/helpdesk>

<https://www.wjgnet.com>

